Figure 1: Accumulation of Fotolon in Pliss lymphosarcoma and healthy tissue



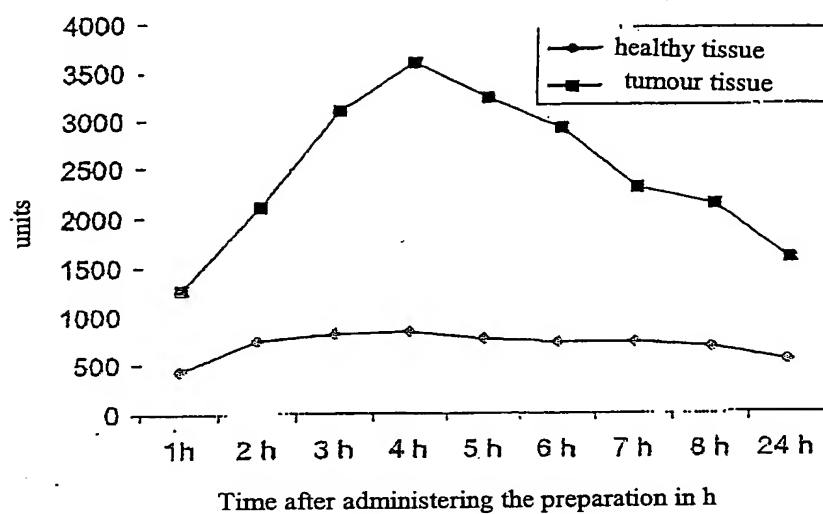

2/2

Figure 2: Accumulation of the agent according to the invention in Pliss lymphosarcoma and healthy tissue

